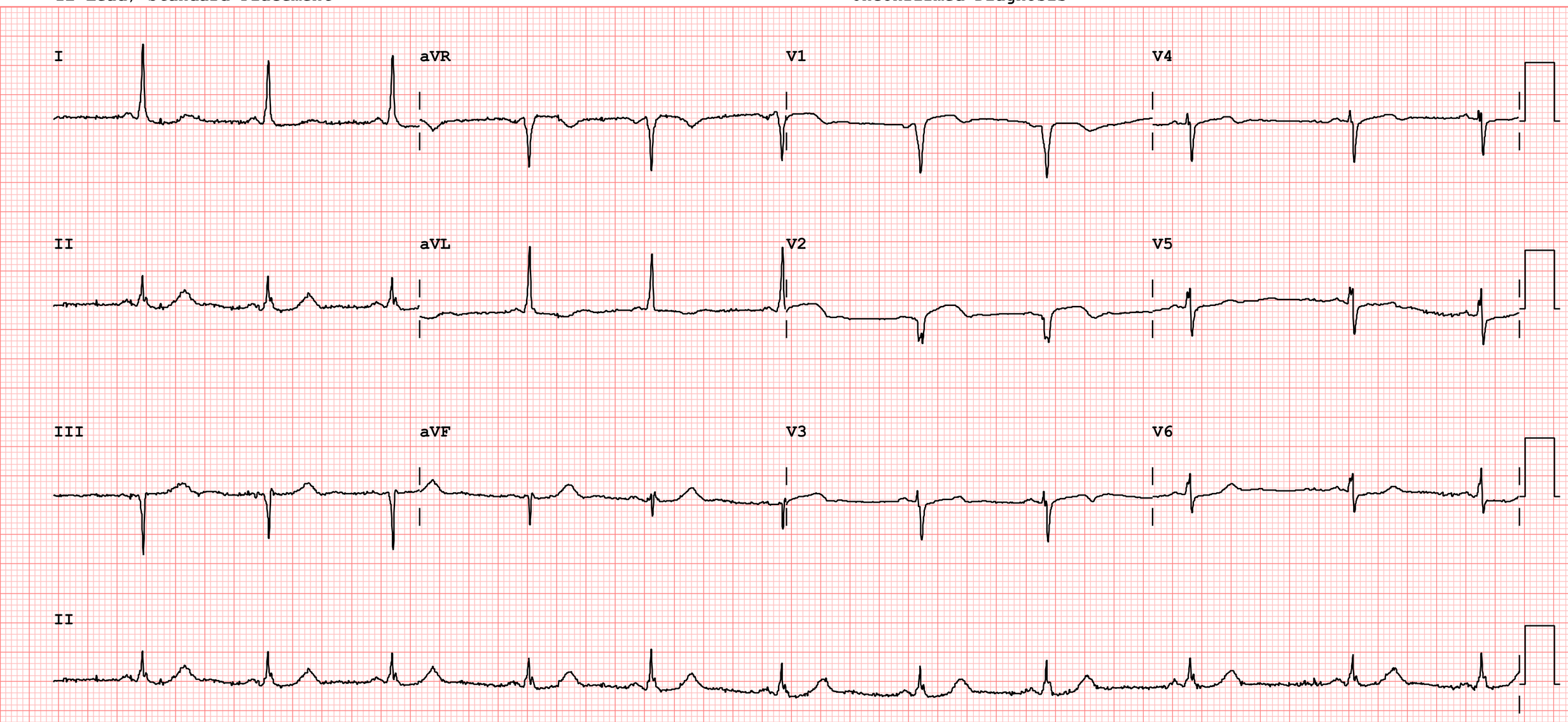
VENNAMPALLY NARAYANA 03/06/2022 12:07:16

70 Years Male SRINIVASA HEART CENTRE,HNK,WGL.

Rate	66	. SINUS RHYTHM	normal P axis, V-rate 50- 99
RR	909	. LOW VOLTAGE, PRECORDIAL LEADS	precordial leads <1.0mV
PR	120	. ANTEROSEPTAL INFARCT, OLD	Q >40mS, V1-V2
QRSD	99		
QT	402		
QTcB	422		
QTcF	415		
--AXIS--			
P	36		
QRS	-5		
T	81		

- ABNORMAL ECG -

12 Lead; Standard Placement Unconfirmed Diagnosis



Device: Speed: 25 mm/sec Limb: 10 mm/mV Chest: 10.0 mm/mV F 60~ 0.15-150 Hz 100B CL P?